



FIG 1. Herpes zoster affecting the neck.



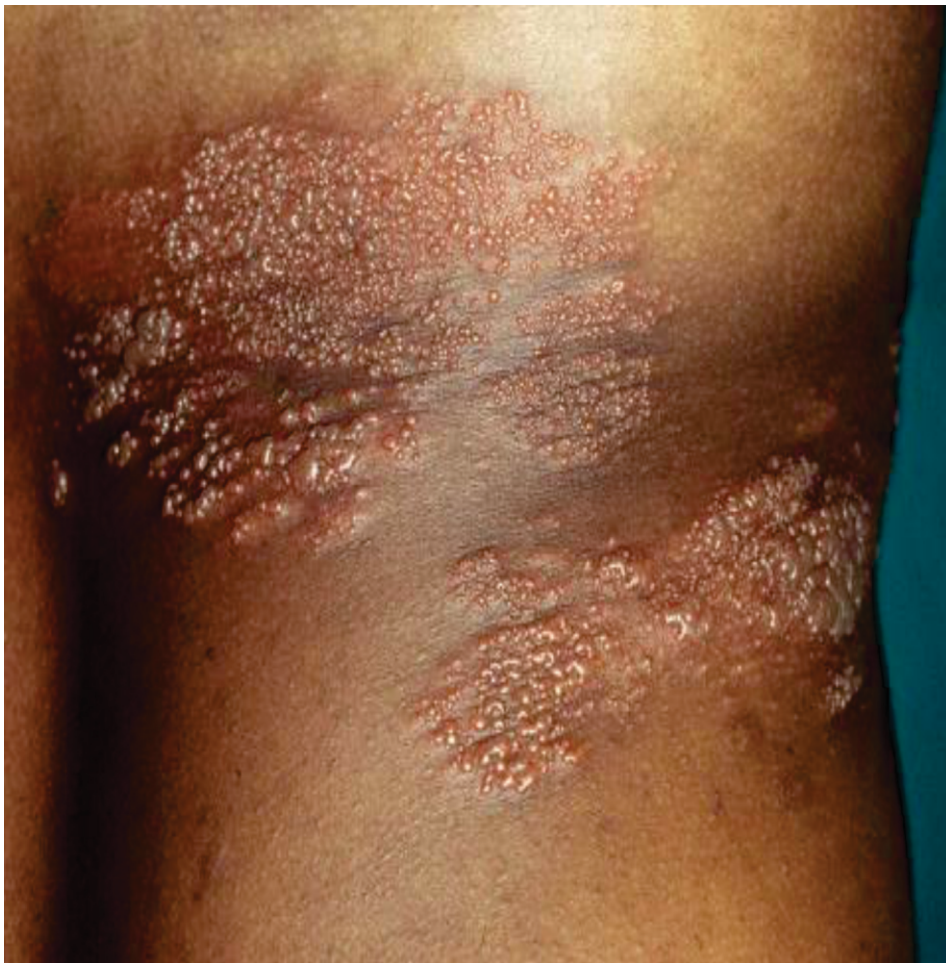

FIG 2. Herpes zoster affecting the trunk.



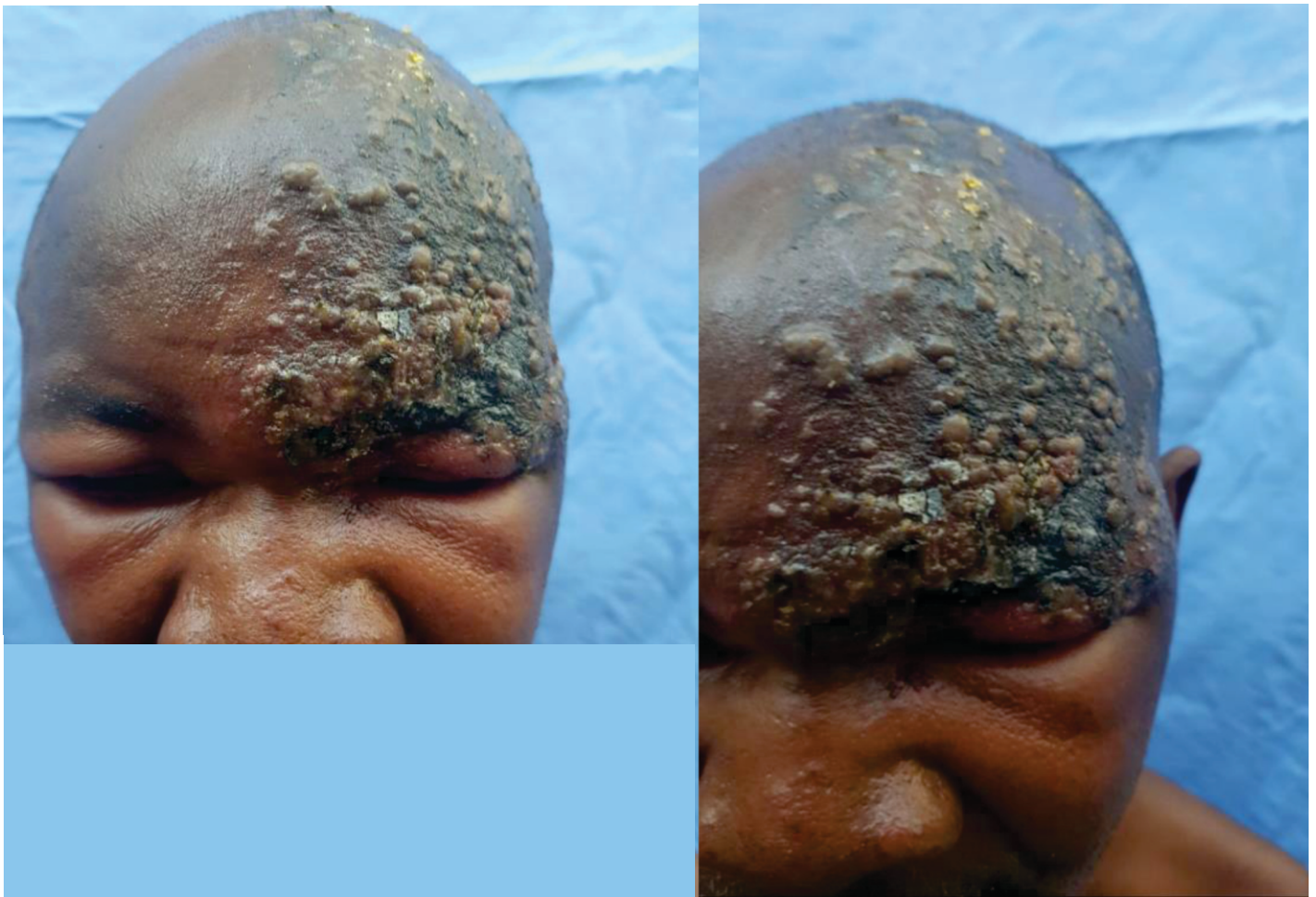

FIG 3(A) and 3(B). Herpes zoster affecting ophthalmic division of trigeminal nerve.



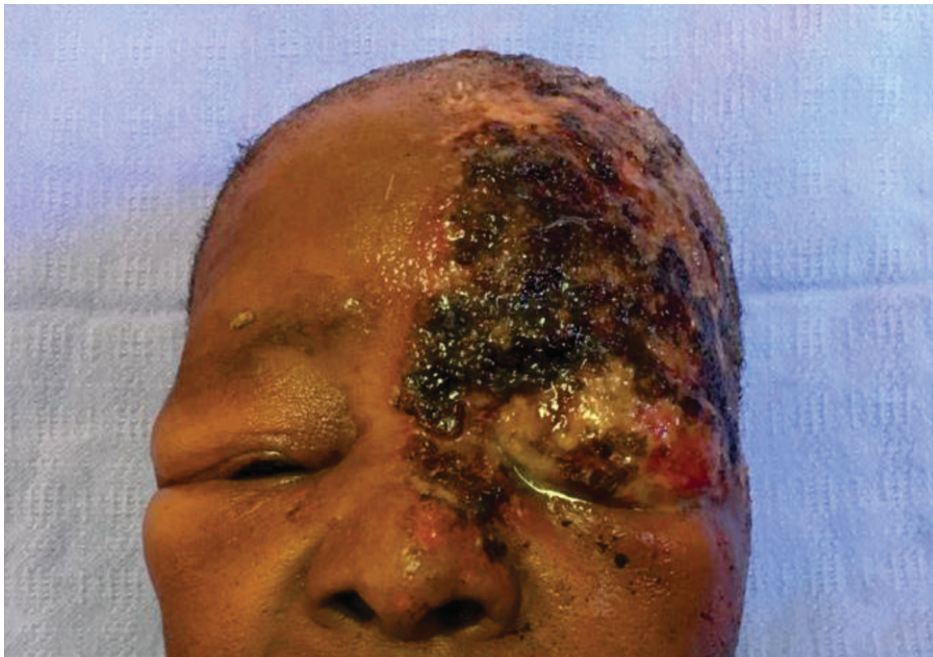

FIG 4. Secondary bacterial infection with a purulent discharge from the eye.



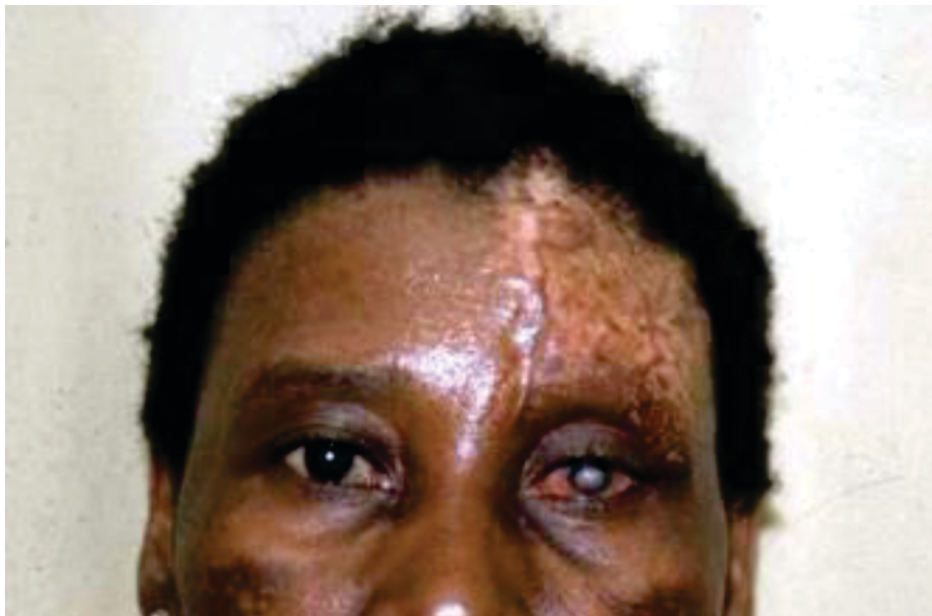

FIG 5. Permanent loss of vision due to ophthalmic zoster.