# PRACTICE POSTER WHICH MOLES MATTER?

**BLUE NAEVUS** 

**"GARMENT" NAEVUS** 

**GIANT MELANOCYTIC NAEVUS** 

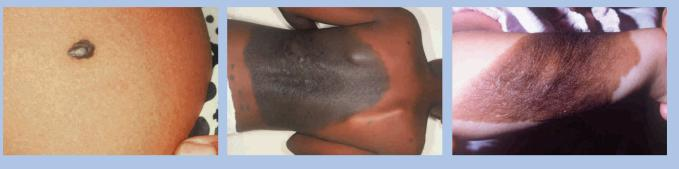

### MULTIPLE ACQUIRED MELANOCYTIC NAEVI

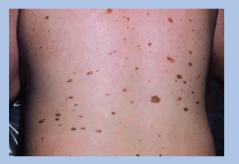

## CRITERIA FOR AN ATYPICAL MOLE

A mole with a macular component (flat with skin discolouring), showing at least three out of the five of the following:

- 1. III-defined OR
- 2. Irregular border
- 3. Irregularly distributed pigmentation
- 4. Background of erythema (redness/inflammation)
- 5. Size greater than 5mm.

## **ATYPICAL MOLE**

#### MALIGNANT MELANOMA

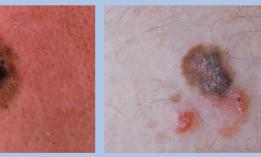

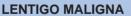

MELANOMA DEVELOPED IN LENTIGO MALIGNA

FAMIL

PRACTIC

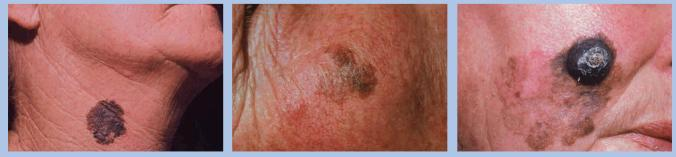

Photographs: Courtesy of Prof WK Jacyk, University of Pretoria

